



The Tale of a Giant Calcaneal Spur Measuring 31 mm: A Rare Case Report

Razieh Shahnazari ¹, Marlena Jabra ², Sina Karaji ³, Niloofar Alimohamadi ⁴, Shahriar Shirzadi ⁵, *

¹ Firoozabadi Clinical Research Development Unit (FACRDU), Department of Radiology, School of Medicine, Iran University of Medical Sciences, Tehran, Iran

² Simon Med Imaging, Florida, USA

³ Department of Radiology, School of Medicine, Iran University of Medical Sciences, Tehran, Iran

⁴ School of Medicine, Iran University of Medical Sciences, Tehran, Iran

⁵ Hamedan University of Medical Sciences, Hamedan, Iran

*Corresponding Author: Hamedan University of Medical Sciences, Hamedan, Iran. Email: shahriar.shirzadi1992@gmail.com

Received: 20 November, 2024; Revised: 20 January, 2025; Accepted: 25 January, 2025

Abstract

Introduction: This study presents a unique case report of a 31 mm calcaneal spur, shedding light on the complexities of heel spur formation and its consequences. The connection between spur length and pain intensity remains uncertain, while factors such as obesity, biomechanical foot disorder, combined tarsal coalition, and loading patterns are implicated in their development.

Case Presentation: A 38-year-old male with chronic plantar fasciitis and persistent heel discomfort presented with a congenitally shorter affected foot. Following initial medical attention for heel pain and an unidentified injection providing temporary relief, his symptoms worsened significantly over three months, reaching a distressing level of 8/10 on the pain scale. Morning and post-rest exacerbations were noticeably mitigated by activity. An X-ray revealed a 31 × 17 mm heel spur at the plantar calcaneal tuberosity with dysplastic rounded mortise and calcaneus. MRI showed evidence of extraarticular non-osseous talocalcaneal coalitions with degenerative changes in the angle of Gissane. It is possible that the patient's problems are due to the initial coalition and secondary heel spur and plantar fasciitis.

Conclusion: This rare case of a 31 mm calcaneal spur emphasizes the diagnostic value of advanced imaging in complex heel pain. While spur size alone may not predict symptoms, associated biomechanical and structural anomalies complicate management. Non-surgical treatments remain primary, but surgical options may be necessary for resistant cases. Further studies are needed to guide treatment strategies for unusually large spurs.

Keywords: Calcaneal Spur, Tarsal Coalition, Plantar Heel Pain, Heel Spur Formation, Plantar Fasciitis, Case Report

1. Introduction

The heel spur, also known as the plantar calcaneal spur (PCS), manifests as a bony protrusion originating from the calcaneal tuberosity. This anatomical feature is notably associated with plantar heel pain, a prevalent concern among adults. The consequential pain can be incapacitating, significantly impacting daily activities and functionality (1, 2). The hallmark manifestation of the calcaneal spur is talalgia, widely recognized as pain in the heel region (3). In a comprehensive study

encompassing both normal subjects and patients afflicted with plantar heel pain, the occurrence of the calcaneal spur was observed in 15.5% of the former (62 out of 400) and 65.9% of the latter (54 out of 82), respectively (4). Notably, around half of the patients diagnosed with plantar fasciitis, who concurrently exhibit plantar heel pain, are also identified to possess heel spurs (5). This data underscores the substantial prevalence of calcaneal spur among those experiencing plantar heel pain, signifying its clinical relevance in this specific context.

The study revealed intriguing findings regarding the length of calcaneal spurs among the participants, with a mean length of 3.86 ± 3.36 mm and a range spanning from 0 to 12.2 mm (6). The etiology of heel spurs is complex, with theories suggesting a combination of factors, including repetitive stress, inflammation, adaptive response to biomechanical forces, and genetic predisposition (1). Heel spurs are commonly observed in patients with heel pain, but their classification based on size is not well established (7). The average size of calcaneal spurs generally ranges from 3 to 5 mm; however, they can vary widely, with spurs larger than 10 mm being less common (8). One study noted that spurs larger than 20 mm are uncommon, with a reported frequency of approximately 1% to 5% in a population of patients with plantar fasciitis or heel pain (8). Cases of spurs larger than 25 mm are even rarer and have been documented in a few case reports (9).

The following discourse will present a unique instance of a 31 mm heel spur. This remarkable size defies conventional norms and offers valuable insights into the formation and implications of heel spurs.

2. Case Presentation

The patient is a 38-year-old male presenting with a prolonged history of plantar fasciitis and heel spur discomfort. He reports experiencing these symptoms for several years. Additionally, the affected foot has a congenital shortening of a few centimeters, though this condition was asymptomatic before the onset of his current complaints. Several years ago, the patient initially sought medical attention due to persistent heel pain and was administered an unidentified injection to the affected area, which provided temporary relief. However, over the last three months, the pain has significantly intensified, becoming more debilitating. The chief complaint is heel pain, exacerbated in the mornings and after rest periods. The pain diminishes with activity but remains persistent. On a pain scale of 1 to 10, the patient rates it at 8, experiencing more discomfort when walking barefoot.

Clinical examination reveals a prominent bony projection upon palpation, and X-ray demonstrates a 34 mm $\times$ 17 mm heel spur at the plantar calcaneal tuberosity. The patient has no evident limitations in mobility or physical activity. He is employed at the Red Crescent and stands for prolonged durations as part of his job responsibilities. Besides the history of an injection to the foot for heel pain several years ago, the patient has no known history of significant trauma or other foot-related issues. He noted swelling in the affected foot concurrent with the pain, alongside a

positive response to non-steroidal anti-inflammatory drugs (NSAIDs) for pain relief.

X-ray studies confirmed the presence of a sizable fragmented heel spur at the plantar calcaneal tuberosity, measuring 31 $\times$ 17 mm, coupled with degenerative changes at the lateral talar facet (Figure 1). The slope of the calcaneal spur is measured at 26.4 degrees (type B), and the calcaneal pitch angle is 18 degrees. Ankle MRI revealed multiple findings, including an extraosseous talocalcaneal coalition with subtle degenerative changes, hypertrophic posterior tibialis tendinosis with insertional interstitial tearing at the medial navicular bone, chronic subluxation of peroneus tendons with lateralization through a torn superior peroneal retinaculum with a large accessory muscle as peroneus quadratus. Additionally, there is a split tendon tear in both the peroneus longus and brevis tendons, along with a dysplastic calcaneus showing a rounded contour of the superior process. There is also evidence of Achilles tendon enthesopathy with trace retrocalcaneal bursitis. A large calcaneal spur with enthesophytic changes involving the origin of the plantar aponeurosis muscle atrophy is seen (Figures 2 - 4).

The patient has experienced relief with pharmacologic intervention using NSAIDs. However, specific treatment and management beyond this modality have not yet been initiated. The patient is scheduled for further evaluation and discussion of potential treatment options, considering the persistent and worsening nature of the symptoms.

3. Discussion

This rare case of a 31 mm calcaneal spur emphasizes the diagnostic and therapeutic complexities associated with large heel spurs. Although commonly seen in patients with plantar heel pain, the role of heel spur size in symptom severity remains unclear. Plantar fasciitis, often the underlying pathology, is present in over two-thirds of symptomatic individuals seeking care for heel pain. Our patient also presented with tarsal coalition, an abnormal fusion between two or more tarsal bones, which is a known contributor to flatfoot and biomechanical alterations. These coalitions may be fibrous, cartilaginous, or bony in nature and can lead to restricted joint motion and subsequent structural changes, including plantar fasciitis and spur formation (10-12). Non-osseous coalitions may be subtle radiographically, requiring MRI for definitive diagnosis. In this case, only secondary degenerative changes were apparent on plain radiographs. MRI revealed multiple abnormalities, including peroneal tendon tears,

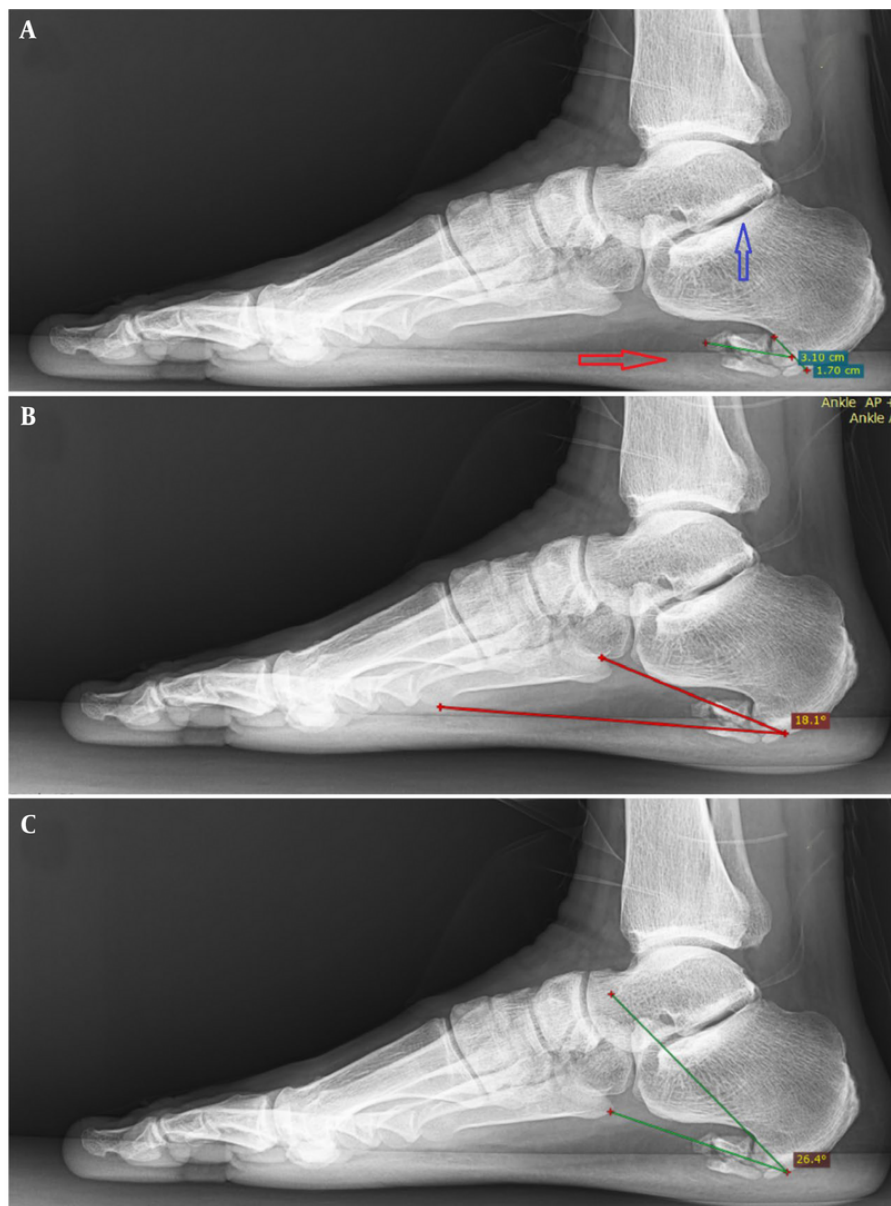

Figure 1. A 38-year-old male complained of heel pain for three months and a history of calcaneal spur some years ago. Lateral foot X-Ray analysis. A, Fragmented heel spurs (indicated by red arrow) and degenerative changes at the lateral talar facet (indicated by blue arrow); B, Plantar calcaneal spur (PCS) slope is 18.1 degrees (type B) (red angle); C, The calcaneal pitch angle is 26.4 degrees (green angle).

posterior tibial tendon involvement, ligament thickening, and plantar fascia inflammation, likely a cumulative result of altered biomechanics and chronic traction due to the coalition. The patient also had a congenital or early developmental transposition of the peroneal tendon and superior peroneal retinaculum tear, further contributing to functional instability. While

the exact cause of the large spur remains uncertain, the combination of congenital anomalies and mechanical dysfunction provides a plausible explanation.

Studies suggest a potential relationship between calcaneal spur dimensions and symptom severity. One study found that 80% of plantar fasciitis patients with morning stiffness also had heel spurs, with a significant

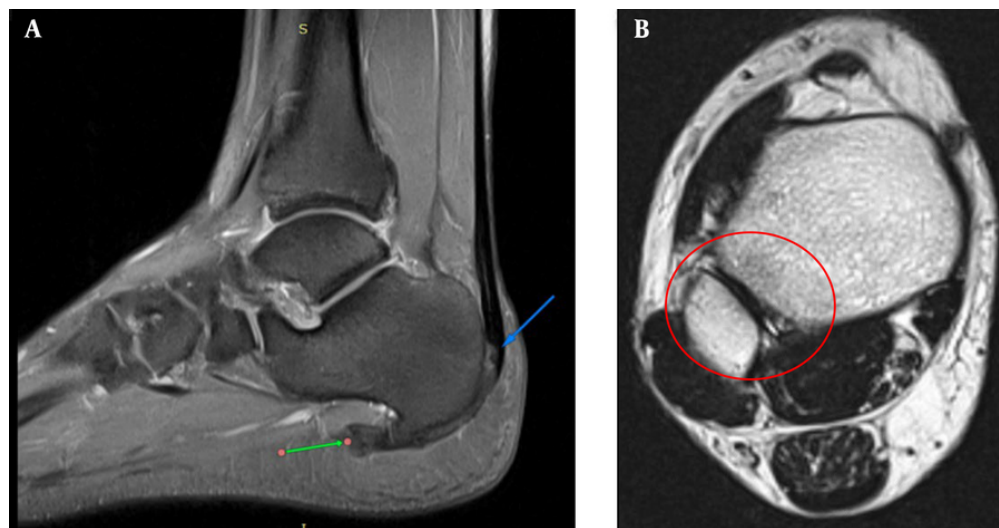

Figure 2. A, These proton density fat-saturated (PDFS) MRI sequences sagittal views show a large calcaneal spur (green arrow) with dysplastic calcaneus with a rounded contour to the superior process with Achilles tendon enthesopathy (blue arrow), tendinitis, and trace retrocalcaneal bursitis; B, Axial T2-weighted non-fat-saturated sequence shows no usual shape of the tibia and fibula with dysplastic changes to these bones (red circle).

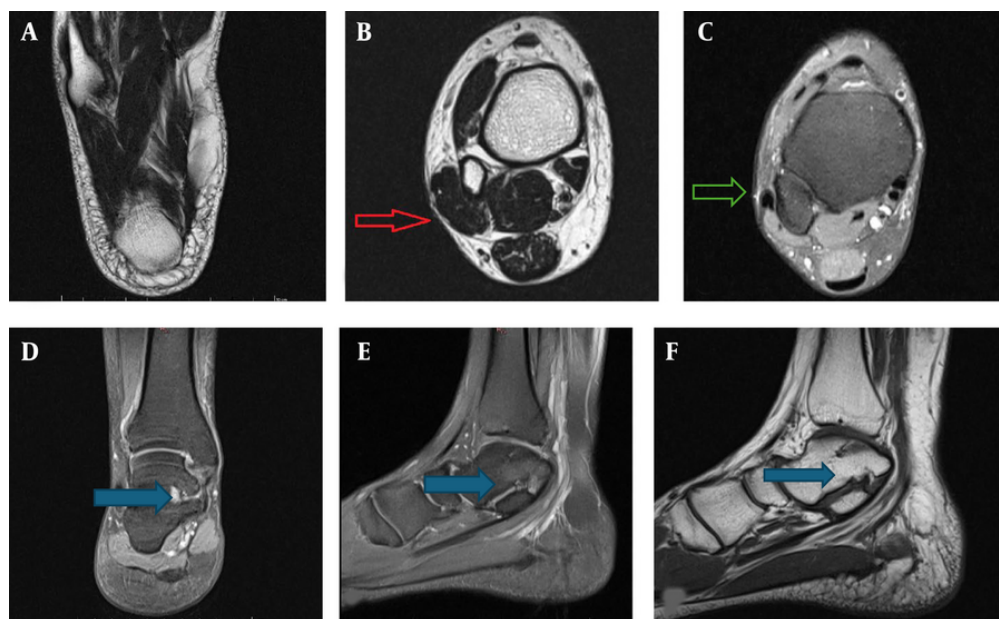

Figure 3. A, This T2 axial view represents normal muscles with no atrophy; B, An accessory muscle in the peroneus compartment (red arrow) as peroneus quadratus; C, On axial PDFS, chronic subluxation of peroneus tendons with lateralization through a torn superior peroneal retinaculum with a large accessory muscle (green arrow). D-F, On coronal and sagittal PDFS, sagittal T2W: An extra-articular non-osseous talocalcaneal coalition (blue arrow).

correlation between spur length and pain (6). Other research found associations between spur angle, length,

and pain intensity (13). However, some studies report no such correlation (14). Notably, spurs measuring 10 - 12



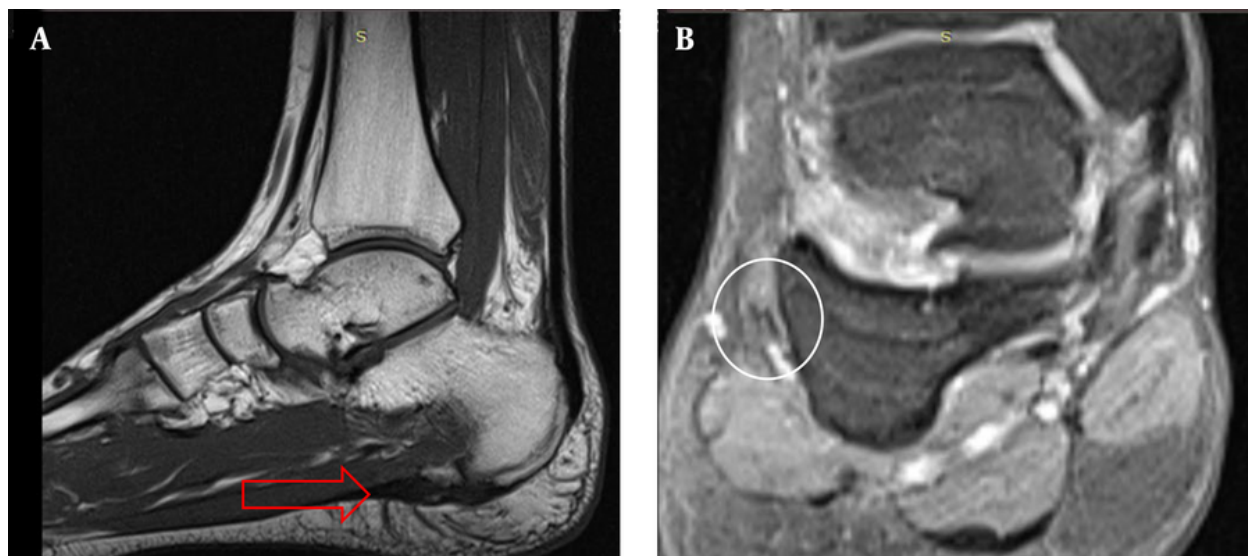

Figure 4. A, This PD (proton density) sagittal suggests small stress-related changes with fasciitis in the plantar calcaneus (red arrow); B, The PDFS coronal view shows a split tendon tear in the peroneus longus (white circle).

mm or more are considered large and are relatively uncommon. One study documented just 6 cases with spurs > 10 mm among 109 patients (15). A few rare case reports describe spurs exceeding 25 mm, including one measuring 35 mm (16). These findings support the idea that unusually large spurs may warrant more aggressive treatment.

Conservative management remains the first line, particularly in cases involving tarsal coalitions, with surgery reserved for persistent or severe symptoms. Factors such as obesity, female gender, and biomechanical stress have been linked to spur formation (17, 18). Emerging non-invasive treatments like percutaneous needle electrolysis (PNE), extracorporeal shock wave therapy (ESWT), low-dose radiation, and high-intensity laser therapy (HILT) have demonstrated potential benefits in treating plantar fasciitis, especially in refractory or complex cases involving large spurs (19-22).

In conclusion, this case illustrates the clinical and radiologic complexity of a rare, unusually large 31 mm calcaneal spur in the presence of underlying structural anomalies, including tarsal coalition and dysplastic calcaneus. While the precise relationship between spur size and pain remains uncertain, this case highlights the value of advanced imaging and comprehensive biomechanical evaluation in patients with chronic heel pain. Given the rarity of similar reports, more

documented cases are needed to better understand the implications and management of large calcaneal spurs.

Footnotes

Authors' Contribution: Study concept and design: R. S. and S. K.; Acquisition of data: R. S., S. K., and N. A.; Analysis and interpretation of data: R. S., M. J., and S. S.; Drafting of the manuscript: R. S. and N. A.; Critical revision of the manuscript for important intellectual content: R. S., M. J., S. K., and S. S.; Statistical analysis: S. K. and S. S.; Administrative, technical, and material support: R. S., S. K., and S. S.; Study supervision: R. S. and S. K.

Conflict of Interests Statement: The authors declare no conflict of interests.

Data Availability: The dataset presented in the study is available on request from the corresponding author during submission or after publication. The data are not publicly available due to privacy and ethical restrictions.

Funding/Support: The present study have no supporter or funding.

Informed Consent: The patient provided written informed consent for the publication of this case report and accompanying images.

References

- Kirkpatrick J, Yassaie O, Mirjalili SA. The plantar calcaneal spur: a review of anatomy, histology, etiology and key associations. *J Anat.* 2017;**230**(6):743-51. [PubMed ID: 28369929]. [PubMed Central ID: PMC5442149]. <https://doi.org/10.1111/joa.12607>.
- Allam AE, Chang KV. *Plantar Heel Pain*. Treasure Island (FL): StatPearls; 2025.
- Velagala VR, Velagala NR, Kumar T, Singh A, Mehendale AM. Calcaneal Spurs: A Potentially Debilitating Disorder. *Cureus.* 2022;**14**(8). e28497. [PubMed ID: 36185871]. [PubMed Central ID: PMC9514376]. <https://doi.org/10.7759/cureus.28497>.
- Prichasuk S, Subhadrabandhu T. The relationship of pes planus and calcaneal spur to plantar heel pain. *Clin Orthop Relat Res.* 1994; (306):192-6. [PubMed ID: 8070194].
- Buchanan BK, Sina RE, Kushner D. *Plantar Fasciitis*. Treasure Island (FL): StatPearls; 2025.
- Kuyucu E, Kocyigit F, Erdil M. The association of calcaneal spur length and clinical and functional parameters in plantar fasciitis. *Int J Surg.* 2015;**21**:28-31. [PubMed ID: 26184993]. <https://doi.org/10.1016/j.ijssu.2015.06.078>.
- Blyton F, Chuter V, Burns J. Unknotting night-time muscle cramp: a survey of patient experience, help-seeking behaviour and perceived treatment effectiveness. *J Foot Ankle Res.* 2012;**5**:7. [PubMed ID: 22420923]. [PubMed Central ID: PMC3361473]. <https://doi.org/10.1186/1757-1146-5-7>.
- Inoue M, Hirano M. Clinical features of heel spur and the relationship between spur size and pain. *Foot Ankle Int.* 2015;**36**(9):1037-43. <https://doi.org/10.1177/1071100715592420>.
- Nagy Z, Varga P. Unusual large calcaneal spur: case report and literature review. *Int J Surg Case Rep.* 2018;**48**:68-71.
- Newman JS, Newberg AH. Congenital tarsal coalition: multimodality evaluation with emphasis on CT and MR imaging. *Radiographics.* 2000;**20**(2):321-32. quiz 526-7, 532. [PubMed ID: 10715334]. <https://doi.org/10.1148/radiographics.20.2.g00mc03321>.
- Kumar SJ, Guille JT, Lee MS, Couto JC. Osseous and non-osseous coalition of the middle facet of the talocalcaneal joint. *J Bone Joint Surg Am.* 1992;**74**(4):529-35. [PubMed ID: 1583047].
- Lawrence DA, Rolen MF, Haims AH, Zayour Z, Moukaddam HA. Tarsal Coalitions: Radiographic, CT, and MR Imaging Findings. *HSS J.* 2014;**10**(2):153-66. [PubMed ID: 25050099]. [PubMed Central ID: PMC4071469]. <https://doi.org/10.1007/s11420-013-9379-z>.
- Sahin R, Sabri Balik M. Does the slope and length of the plantar calcaneal spur affect the clinic? *Acta Orthop Belg.* 2023;**89**(1):146-51. [PubMed ID: 37294999]. <https://doi.org/10.52628/89.1.10881>.
- Zhang L, Cheng HW, Xiong LJ, Xia ZR, Zhang MY, Fu SJ, et al. The Relationship between Calcaneal Spur Type and Plantar Fasciitis in Chinese Population. *Biomed Res Int.* 2020;**2020**:5679629. [PubMed ID: 32596331]. [PubMed Central ID: PMC7293741]. <https://doi.org/10.1155/2020/5679629>.
- Ahmad J, Karim A, Daniel JN. Relationship and Classification of Plantar Heel Spurs in Patients With Plantar Fasciitis. *Foot Ankle Int.* 2016;**37**(9):994-1000. [PubMed ID: 27177888]. <https://doi.org/10.1177/1071100716649925>.
- Kose O, Guler F. Bizarre calcaneal spur: a case report. *Int J Surg Case Rep.* 2018;**48**:1-4. [PubMed ID: 29778031]. [PubMed Central ID: PMC6026724]. <https://doi.org/10.1016/j.ijssu.2018.05.003>.
- Basdelioglu K. Radiologic and Demographic Characteristics of Patients With Plantar Calcaneal Spur. *J Foot Ankle Surg.* 2021;**60**(1):51-4. [PubMed ID: 33172781]. <https://doi.org/10.1053/j.jfas.2020.06.016>.
- Cho BW, Choi JH, Han HS, Choi WY, Lee KM. Age, Body Mass Index, and Spur Size Associated with Patients' Symptoms in Plantar Fasciitis. *Clin Orthop Surg.* 2022;**14**(3):458-65. [PubMed ID: 36061842]. [PubMed Central ID: PMC9393285]. <https://doi.org/10.4055/cios21263>.
- Fernandez-Rodriguez T, Fernandez-Rolle A, Truyols-Dominguez S, Benitez-Martinez JC, Casana-Granell J. Prospective Randomized Trial of Electrolysis for Chronic Plantar Heel Pain. *Foot Ankle Int.* 2018;**39**(9):1039-46. [PubMed ID: 29771148]. <https://doi.org/10.1177/1071100718773998>.
- Saggini R, Migliorini M, Carmignano SM, Ancona E, Russo C, Bellomo RG. Inferior heel pain in soccer players: a retrospective study with a proposal for guidelines of treatment. *BMJ Open Sport Exerc Med.* 2018;**4**(1). e000085. [PubMed ID: 29527319]. [PubMed Central ID: PMC5841518]. <https://doi.org/10.1136/bmjsem-2015-000085>.
- Okcu M, Tuncay F, Kocak FA, Erden Y, Ayhan MY, Kaya SS. Do the presence, size, and shape of plantar calcaneal spurs have any significance in terms of pain and treatment outcomes in patients with plantar fasciitis? *Turk J Med Sci.* 2023;**53**(1):413-9. [PubMed ID: 36945957]. [PubMed Central ID: PMC10387834]. <https://doi.org/10.55730/1300-0144.5598>.
- Yin M, Chen N, Huang Q, Marla AS, Ma J, Ye J, et al. New and Accurate Predictive Model for the Efficacy of Extracorporeal Shock Wave Therapy in Managing Patients With Chronic Plantar Fasciitis. *Arch Phys Med Rehabil.* 2017;**98**(12):2371-7. [PubMed ID: 28634056]. <https://doi.org/10.1016/j.apmr.2017.05.016>.